Accredited by the American College of Radiology

AIC ADVANCED IMAGING CENTER **PHYSICIAN NEWYS**

www.aicscan.com November 2013

Unknwon Case: LLQ Abdominal Pain

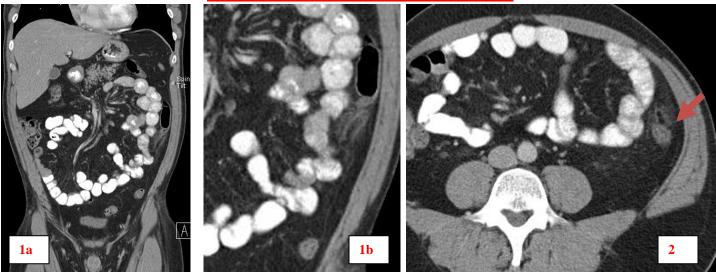

<u>CLINICAL PRESENTATION</u>: This 40-year-old patient presented with 3-day history of LLQ pain. Good appetite and normal bowel movements. Pain not reproduced by stretching, bending. Abdominal exam: Mild but definite localized LLQ pain without guarding. VS normal. No fever. A 64-slice CT of the abdomen/pelvis with/without contrast was performed to rule out diverticulitis.

IMAGING FINDINGS: Fig. 1a-b: Coronal image of the abdomen/pelvis with a magnified view (1b) of the LLQ. Fig. 2: Axial post-contrast view of the lower abdomen.

There is a 1x2 cm abnormality abutting the descending colon with central fat density and surrounding stranding/inflammation. No fluid collection. No diverticula or colonic wall thickening.

<u>DIFFERENTIAL DIAGNOSIS</u>. LLQ inflammatory changes can be seen with **diverticulitis**. However, lack of diverticula or bowel wall thickening in this case is against this diagnosis. If fofund in the RLQ, **appendicitis** would be in the DDX. However, the above findings are most compatible with **epiploic appendagitis**.

DISCUSSION: Epiploic (or Omental) Appendices (or Appendices Epiploicae) are projections of adipose tissue (peritoneum) that extend from the colon surface into the abdominal cavity. They are 1-2 cm thick and 3-5 cm long. In the average adult, they typically number between 50-100. Normally, appendices epiploicae are not visible on CT scan because they blend with surrounding fat. As a result of limited blood supply, shape and mobility, appendices epiploicae are prone to torsion and subsequent ischemia and infarction. Acute torsion results in a local inflammatory process called epiploic appendagitis. This condition clinically presents as localized abdominal pain in one of the lower quadrants, since the sigmoid colon and cecum are more common sites of involvement. DDX: CT can help differentiate this clinical presentation from acute appendicitis, diverticulitis, or other causes of an acute abdomen. Treatment is medical. Symptoms typically resolve in 4 to 7 days. NSAIDs and narcotics are typically administered.

Ray Hashemi, MD

Ray H. Hashemi, M.D., Ph.D. Diplomat American Board of Radiology

~ 43731 N. 15th St. West	~ Lancaster, CA 93534	~ Tel: (661) 949-8111	~ Fax: (661) 949-6600	~ <u>www.aicscan.com</u>
~ 25842 Tournament Road	~ Valencia, CA 91355	~ Tel: (661) 255-0060	~ Fax: (661) 255-0024	~ <u>www.aicscan.com</u>
~ 607 West Ave Q	~ Palmdale, CA 93550	~ Tel: (661) 456-2020	~ Fax: (661) 456-2021	~ <u>www.aicscan.com</u>
~ 900 Heritage Dr., Bldg B	~ Ridgecrest, CA 93555	~ Tel: (760) 446-1999	~ Fax: (760) 446-1910	~ <u>www.aicscan.com</u>